

AD-A058 449

LOUISVILLE UNIV KY DEPT OF OPHTHALMOLOGY  
MECHANISMS OF RETINAL DAMAGE FROM CHRONIC LASER RADIATION.  
AUG 77 T LAWWILL, S CROCKETT, G CURRIER

F/G 20/5  
THRE--ETC(U)  
DAMD17-74-C-4026

UNCLASSIFIED

NL

[ OF ]

AD  
A058449



Unclassified

**LEVEL**  
REPORT NUMBER IV

AD: \_\_\_\_\_

8  
B.S.

MECHANISMS OF RETINAL DAMAGE  
FROM CHRONIC LASER RADIATION  
Thresholds and Mechanisms

Annual Report

by

Theodore Lawwill, M.D.  
S. Crockett, Ph.D.  
Glenna Currier, B.S.

August 1977

Supported by

U.S. ARMY MEDICAL RESEARCH AND DEVELOPMENT COMMAND  
Fort Detrick, Frederick, Maryland 21701

DDC  
RECEIVED  
SEP 7 1978  
F

Contract No. DAMD17-74-C-4026

Department of Ophthalmology  
University of Louisville  
School of Medicine  
Louisville, Kentucky 40202

This document has been approved for public release;  
its distribution is unlimited.

The findings in this report are not to be construed  
as an official Department of the Army position unless so  
designated by other authorized documents.

78 08 31 051

Unclassified

ADA 058449

AD No. \_\_\_\_\_  
DDC FILE COPY

REPORT DOCUMENTATION PAGE		READ INSTRUCTIONS BEFORE COMPLETING FORM
1. REPORT NUMBER	2. GOVT ACCESSION NO.	3. RECIPIENT'S CATALOG NUMBER
4. TITLE (and Subtitle) Mechanisms of Retinal Damage from Chronic Laser Radiation Thresholds and Mechanisms		5. TYPE OF REPORT & PERIOD COVERED Annual Report no. 4, 1 Nov 1976 - 31 Oct 1977
6. AUTHOR(s) Theodore Lawwill, M. D., Steve Crockett, Ph. D. Glenna Currier, B. S.		7. PERFORMING ORG. REPORT NUMBER
8. PERFORMING ORGANIZATION NAME AND ADDRESS Department of Ophthalmology University of Louisville School of Medicine Louisville, Kentucky 40202		9. CONTRACT OR GRANT NUMBER(s) DAMD 17-74-C-4026
10. CONTROLLING OFFICE NAME AND ADDRESS U.S. Army Medical Research and Development Command Fort Detrick, Frederick, Maryland 21701		11. PROGRAM ELEMENT, PROJECT, TASK AREA & WORK UNIT NUMBERS 62772A 3E762772A813/00.011
12. MONITORING AGENCY NAME & ADDRESS (if different from Controlling Office)		13. REPORT DATE August 1977
		14. NUMBER OF PAGES 43 pages
		15. SECURITY CLASS. (of this report) Unclassified
		15a. DECLASSIFICATION/DOWNGRADING SCHEDULE
16. DISTRIBUTION STATEMENT (of this Report)  Approved for public release; distribution unlimited  12 43 p.		
17. DISTRIBUTION STATEMENT (of the abstract entered in Block 20, if different from Report)		
18. SUPPLEMENTARY NOTES		
19. KEY WORDS (Continue on reverse side if necessary and identify by block number)  Light damage Retina Laser Electroretinography		
20. ABSTRACT (Continue on reverse side if necessary and identify by block number)  This report concerns data produced on threshold exposures for chronic light damage to the retina in a rhesus monkey model. Thresholds for laser lines at 457.9, 488, 514.5 and 590 nm are repeated along with a description of the functional and anatomical changes found.		

78 08 31 051  
404 816

## ABSTRACT

↘ The effect upon the retina of exposure to large fields of bright visible light has been evaluated. The thresholds for permanent retinal damage for four hour exposures in rhesus monkeys have been established for white light, and laser lines of 514.5 nm, 488 nm, 457.9 nm, and 590 nm. The damage has been evaluated by ophthalmoscopy, electroretinography and light and electron microscopy. The shortest wavelength light (457.9 nm) is more effective in causing damage, particularly histological damage, which is spread throughout the fundus and throughout the retina layers. Functional damage shown by the electroretinogram follows a different action spectrum without the increased effect in the blue. There appears to be more than one mechanism for retinal damage in chronic light exposure, and at least one mechanism is not dependent solely upon the visual pigment and the pigment epithelium. Thresholds of permanent damage appear to be within one or two log units of light levels encountered in the normal visual environment. Newer data suggest that this damage is additive. Daily one hour exposures for four days produce damage equivalent to a single four hour exposure at the same retinal irradiance.

## FOREWARD

In conducting the research described in this report, the investigator adhered to the "Guide for Laboratory Animal Facilities and Care," as promulgated by the Committee on the Guide for Laboratory Animal Resources, National Academy of Sciences-National Research Council.



# TABLE OF CONTENTS

Abstract. . . . .	i
Foreward. . . . .	i
Table of Contents . . . . .	ii
Purpose of Project. . . . .	1
Introduction. . . . .	2
Methods . . . . .	3
Results . . . . .	9
Discussion. . . . .	31
Summary . . . . .	33
Recommendations . . . . .	35
Bibliography. . . . .	36

ADDITIONAL for	
WMS	Write Section <input checked="" type="checkbox"/>
DOC	Buff Section <input type="checkbox"/>
UNANNOUNCED	
J S I I I I I I I I	
DISTRIBUTION/AVAILABILITY CODES	
SPECIAL	
A	-

## PURPOSE OF PROJECT

This study was undertaken to determine the potential hazards of chronic exposure of the eye to radiation produced by the argon laser. The initial work involved the determination of threshold intensities for exposure to the laser and to noncoherent white light for comparison. As the project progressed, a second aim of investigating the mechanisms of the damage caused by laser and white light was added.

## INTRODUCTION

Our work in chronic light damage began in 1967, shortly after Noell's (1966) report on retinal damage in rats. We have established the permanent damage threshold for white light and several lines of the argon laser in rabbits (Lawwill, 1973) and monkeys (Lawwill, 1972, 1973, 1976). The threshold retinal irradiance for damage in these two diurnal animals for four hour exposures to white light is at least three log units higher than that in the rat (Lawwill, 1972, 1973). Noell (1971) has reported that in the rat the damage shows a spectral sensitivity similar to visual sensitivity. The spectral sensitivity in the rat is different from what we have found (Lawwill, 1972, 1973) and from that which Ham (1975) has reported in monkeys.

In our experimental model, we are exposing a large area of the posterior pole to a relatively even illumination of moderately bright light for a period of hours. We are not dealing with the thermal damage caused by small spot laser burns and photocoagulation. The level of light we use is unlikely to raise the temperature of the retina even one centigrade (Clarke and Geeraets, 1969).

We find not only that the threshold is lower with blue light, but that the morphological changes may be slightly different from those previously described for white light and 514.5 nm laser light. Primary damage occurs in retinal layers which we think of as relatively transparent to the damaging wavelength. We find that no retinal layer has a threshold different from other layers and that the variability throughout

a single fundus is large, both as to which layer is affected and as to whether there is damage. The location and degree of damage may be very different in physically adjacent areas of the fundus.

#### METHODS

The experimental animals are female rhesus monkeys weighing between 3 and 4 kg. Prior to exposure, the animal is given 0.12 mg of atropine sulfate and 8 mg of phencyclidine HCl intramuscularly. When the monkey is sedate, it is placed in a primate chair. Initiation of anesthesia is by means of a 20 mg/kg intravenous dose of sodium pentobarbital. A constant intravenous infusion of sodium pentobarbital (0.22 mg/min., 2.84 mg/ml) is begun and is continued throughout the four hour exposure. The eye to be exposed is dilated with one drop each of atropine 1%, tropicamide 1%, and phenylephrine 10%. The light is presented to the eye in Maxwellian view as diagrammed for the white light source in figure 1. The eye lid is held open by a blepharostat or adhesive tape and saline irrigation keeps the cornea moist. The alignment and position of the eye in the exposure beam are constantly observed on closed-circuit television. The intensity of exposure is constantly monitored via a beam splitter in the light path reflecting on an Eppley thermopile. All exposures are for a period of four hours with a constant intensity light source covering either 50.1 degrees solid angle ( $1.5 \text{ cm}^2$ ) or 102 degrees solid angle ( $2.5 \text{ cm}^2$  of retinal area). The intensity of the beam is measured with a Gamma Scientific Model 2020a



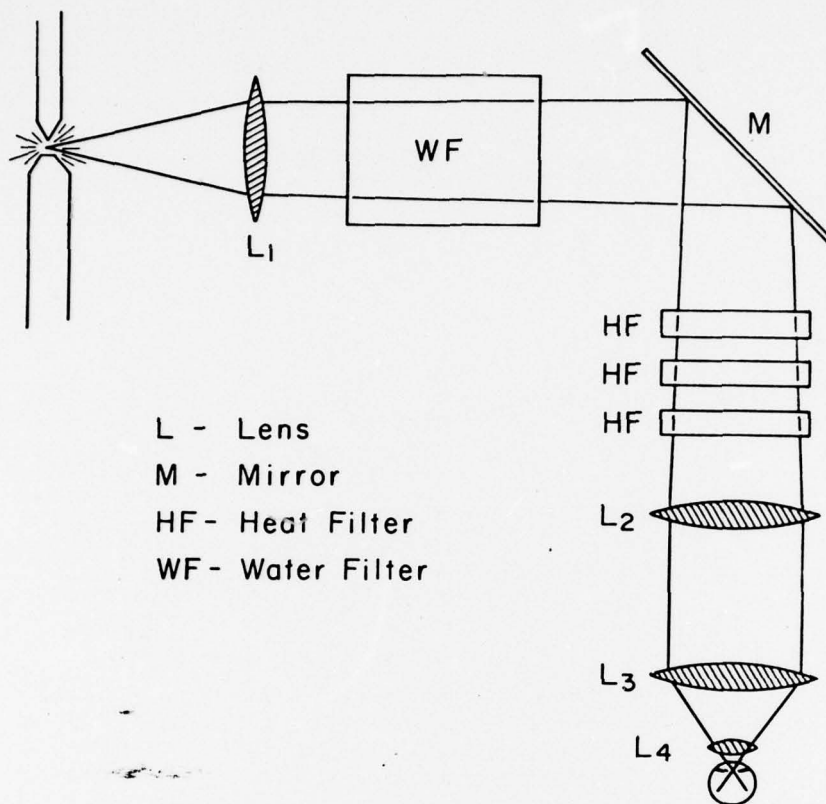

Figure 1

This is a schematic drawing of the light exposure optics for white light. The collimated beam is passed through water (W.F.) and glass (HF) heat filters and through the final lens (L3, L4) into the eye. The beam is focused in the pupil and spreads out to cover a very large area of the fundus. For laser exposures, an expanded collimated beam is passed through the final lens only and produces an even pattern of illumination over the same large area of the fundus.

spectroradiometer calibrated with a standard spectroradiometric source traceable to the National Bureau of Standards.

The homogeneity of the field is checked with a small (2.5 mm diameter) cosine receptor by measuring the intensity at the center and edge of the field. The uniformity is maintained within 30%.

The retinal area exposed is calculated both from the

angle of convergence of the incident beam and from direct measurement of the chord of the exposed section and the diameter of the eye using a freshly enucleated monkey eye. The area value used in calculating the irradiance is taken from the direct measurement. There is about a 20% difference between the two results.

We evaluate retinal damage induced by light by four measures: ERG, ophthalmoscopy, light and electron microscopy. Our methods of evaluation have been reported (Lawwill, 1973, 1972, and 1976).

The flash ERG is recorded prior to exposure at least twice a week until a stable amplitude is achieved. At 24, 72, and 144 hours after exposure, and two or three times per week thereafter, the ERG is recorded binocularly by the procedure established in this laboratory (Lawwill, 1972). In brief, the animal is tranquilized with 8 mg phencyclidine HCl, I.M., and the pupils are dilated with tropicamide 1% and phenylephrine 10%. Modified Burian-Allen type monkey contact lens electrodes are inserted and the animal is preadapted in a  $1370 \text{ cd/m}^2$  white ganzfeld hemisphere. The stimulus is provided by a Grass PS2 photostimulator with the intensity set at sixteen. The xenon flash lamp of the Grass instrument is placed inside the hemisphere to provide a ganzfeld type stimulus. ERG's are recorded, beginning three minutes after completion of two minutes light adaptation, and then every three minutes for twenty-seven minutes. A typical ERG daily record for one monkey is shown in figure 2. For presentation, the a- and b-wave amplitudes for each eye for the seventh flash, i.e. following twenty-one min-

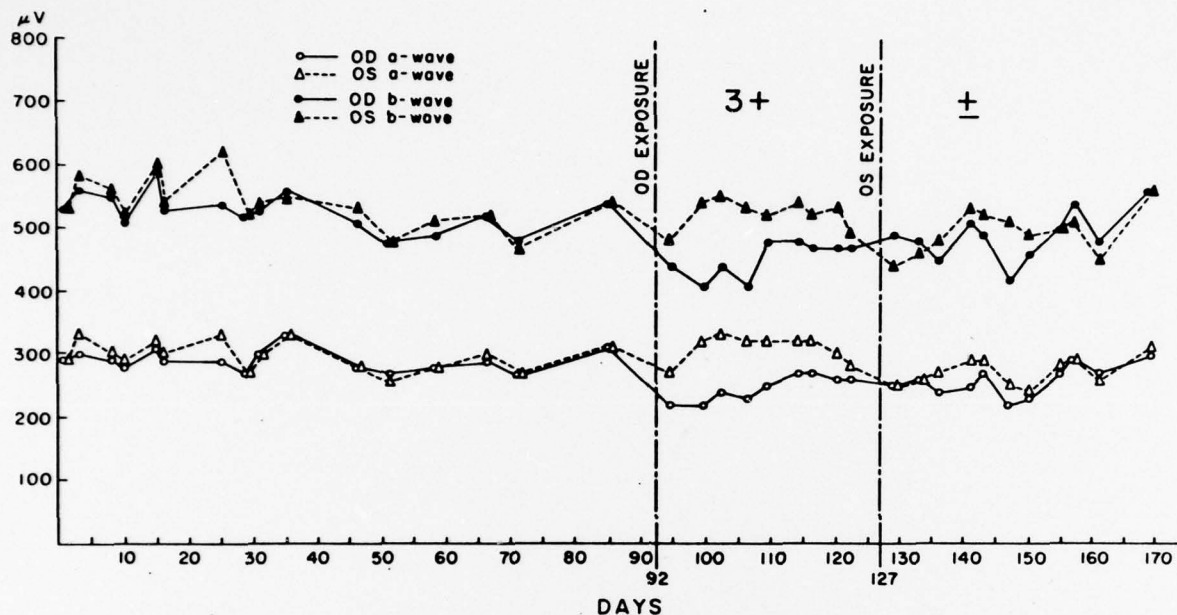

Figure 2

This is the record of the ERG a- and b-wave amplitudes of both eyes of a monkey over a 170 day period. The points are for the seventh flash in a series recorded every three minutes after beginning dark adaptation. The day of exposure is marked for each eye. The grades assigned for damage are recorded above.

utes of dark adaptation, for each day are charted. Evaluation of the functional damage after exposure is made on the basis of the decrease in amplitude and the persistence of this decrease after exposure. The response of the opposite eye serves as a control during this period. The damage is graded on a scale from 0 to 4+. In all cases, the quantification of damage is carried out in a double blind manner.

Ophthalmoscopy is performed regularly before and after exposure with the indirect ophthalmoscope; and any change is graded on a scale of 0 to 4+, without the grader having knowledge of the exposure level. The slightest question of edema or pigmentary change is graded as +. A definite change in appearance of the fundus no matter how transient, is graded 1+. A 4+ grading is assigned when there is extensive damage to the retina and pigment epithelium which persists indefinitely, showing apparently stable findings two to eight months after exposure.

The second eye is used as an experimental eye well after the first eye has stabilized, usually after sixty days. The monkeys are terminated at various intervals after the second eye is exposed, usually sixty days following exposure. The animal is anesthetized. The eyes are immediately enucleated, slit circumferentially, and placed in phosphate buffered glutaraldehyde solution (Sabatini, 1963) at room temperature. After twenty-four hours, the eyes are removed from the fixation and divided in half through the macula and optic disc. One half is processed for paraffin embedded light microscopy. The other half is placed in phosphate buffered wash solution according to the technique of Gordon, et al., (1963), and post fixed in phosphate buffered 1%  $\text{OsO}_4$  solution (Millonig, 1961) at four degrees C. for one hour. The tissue is rinsed and dehydrated in a graded series of ethanols, then infiltrated with Maraglas 655. At this time the eye is cut into small pieces in a grid system and oriented in flat embedding molds containing Maraglas.



The LKB ultramicrotome is used to further orient the blocks so that a perpendicular plane of the retinal layers can be viewed. Sections 0.5  $\mu\text{m}$  to 1  $\mu\text{m}$  are placed on glass slides and stained with a phosphate buffered 1% toluidine blue, viewed and photographed with a Zeiss photomicroscope.

Thin sections exhibiting silver and gold interference colors are picked up on 300 by 150 mesh grids, triple stained with Reynolds lead citrate (1963) uranyl acetate and lead citrate, and examined with a Siemen's Elmiskop 1A electron microscope.

Histological change in each of six retinal layers is graded and recorded separately, without the examiner having knowledge of the exposure history of the specimen. A slightly different grading system is applied for each of the six layers. In general, the least observable change from normal architecture is graded +. In the case of pigment epithelium, this means a change in the morphology of the pigment, and an increase in mitochondrial swelling. For the cone outer segments, + means mild shrinkage and distortion of the proximal discs; for the rod outer segments, vesicle formation and minor thumbprint patterns, for the inner segments, swelling of mitochondria and distortion of the junction with the outer segment; for the outer nuclear layer, swelling with a decreased density of nuclei; for the inner nuclear layer, cellular swelling and minor nuclear chromatin clumping; and for the ganglion cell layer, minor swelling. For this grading system the variable swelling of the fiber layers is not included, though swelling in the plexiform layers is also apparent evidence of damage.

The category of 1+ for each layer begins with the detection of those changes which imply cell death, such as cellular membrane disruption or pycnosis of nuclei, when limited to only an occasional cell in the layer. 2+ and 3+ signify death of more cells and 4+ indicated severe damage or total loss of elements within that layer. The results section will better illustrate the histological grading system.

### RESULTS

Figure 3 is an electron micrograph showing the mildest effects of light on the pigment epithelium. There is a trans-

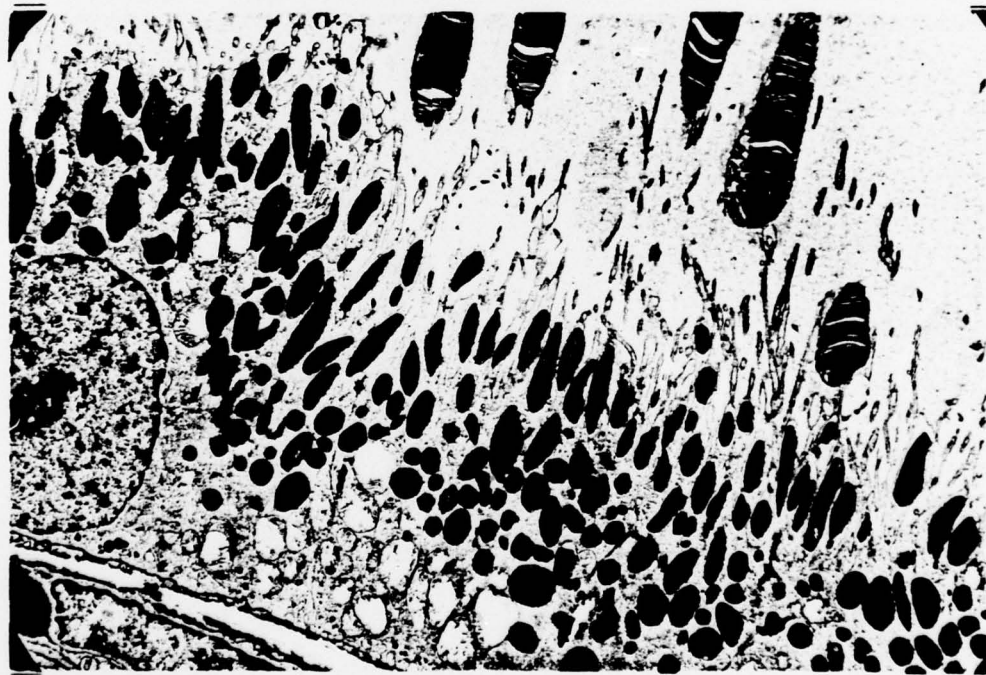

Figure 3

Electron micrograph (x5,000) of portion of pigment epithelial cell and adjacent outer segments showing "balled-up" of pigment granules and mitochondrial swelling. These minor changes which are not as evident in normal eyes are graded ±.

formation of the pigment from the normal cigar-shaped bodies to rounder, larger "balled-up" forms located more deeply in the cell. There are also associated lipofuscin granules. The earliest swelling of the mitochondria is shown. This section would be graded a + change of the pigment epithelium. Figure 4 (Plate I) shows 1+ changes of the pigment epithelium using light microscopy of a thick plastic embedded section. In this retinal section near the macula, there is some "balling-up" of the pigment epithelium. There are also early changes in the nuclei consisting of crenation. Figure 5 (Plate I) shows 3+ changes in the pigment epithelium with loss of pigment from pigment epithelial cells, swelling, and the beginning formation of phagocytes. Pigment is included in the phagocytic cells rather than in the pigment epithelium in some areas. Figure 6 (Plate I) shows almost total loss of pigment epithelial cells with extensive phagocytosis in the area of the outer segments and pigment epithelium. This is a 4+ change in the pigment epithelium.

Figure 7 is an electron micrograph showing the earliest distortions of the outer segments. This + change consists of vesicle formation seen in the lamellae and mild distortion of the outer segments. Figure 8 also shows + changes in the outer segment area. This swelling of outer segments is quite prominent as an early change and may still be present up to two months after the initial insult. Figure 9 (Plate I) shows 2+ changes in the outer segments. There is severe distortion of the outer segment area and some outer segments are missing. Figure 10 (Plate I) shows 4+ changes with complete loss of

outer segments.

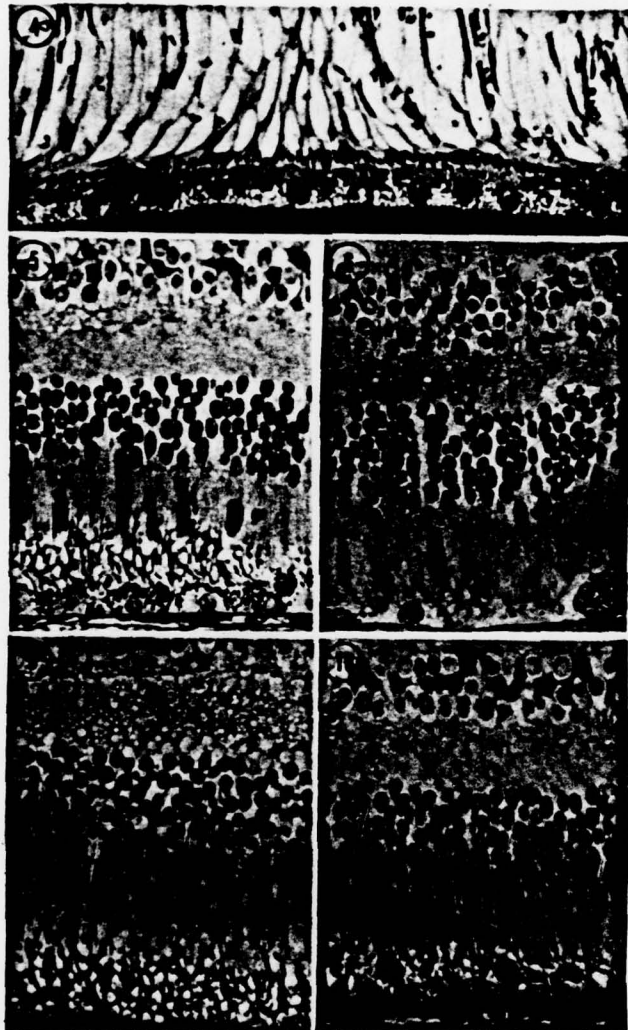

Figure 4

Light photomicrograph (x600) of the pigment epithelium showing extensive mitochondrial swelling and mild crenation of pigment epithelial nuclei. These changes are graded  $\pm$ .

Figure 5

Light photomicrograph (x400) showing 3+ changes in the pigment epithelium with cellular swelling, loss of pigment from the cells and the



beginning of phagocyte formation with engulfed pigment.

Figure 6

Light photomicrograph (x400) showing 4+ pigment epithelial changes with total loss of the pigment epithelium and extensive phagocytosis.

Figure 9

Light micrograph (x400) showing 2+ changes in the outer segments with severe distortion of the outer segments and with some segments totally disrupted.

Figure 10

Light micrograph (x400) showing complete destruction (4+) of outer segments. The entire receptor cell is affected in this area.

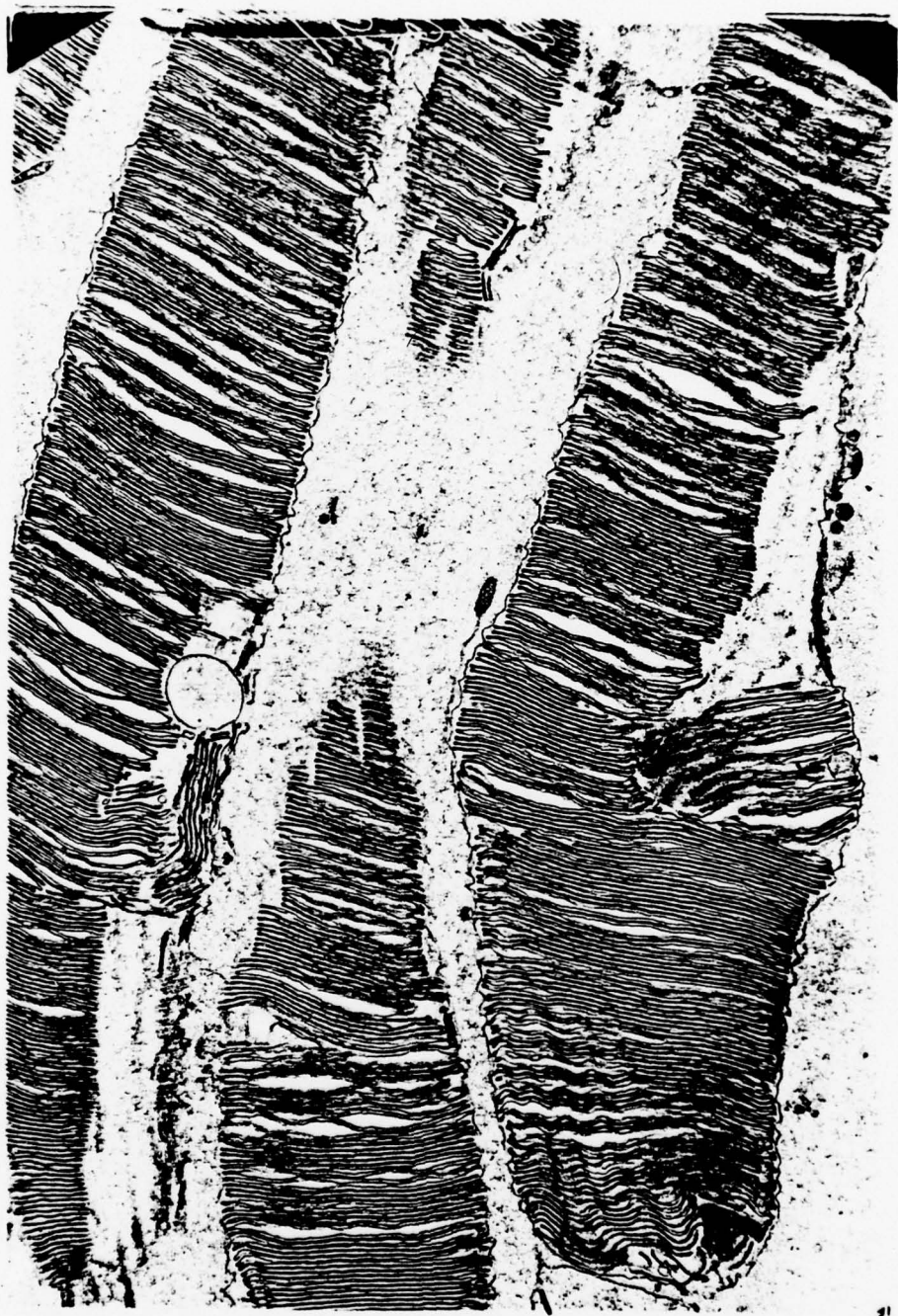

Figure 7

Electron micrograph (x22,000) of + changes in the outer segments. There is vesicle formation and disorientation of the lamellae of the outer segments.



Figure 8

• Electron micrograph (x9,000) of + damaged outer segments. This swelling and separation of the cellular membrane can persist for several months after the exposure.

Figure 11 is an electron micrograph showing a swollen cone inner segment surrounded by normal rod inner segments. The mitochondria of the cone are particularly swollen and the connection to the outer segment is distorted, but the segment appears viable. This is graded as a + change of the inner segments. Figure 12 (Plate II) shows 1+ changes of the inner segments. The inner segments are more severely swollen, and





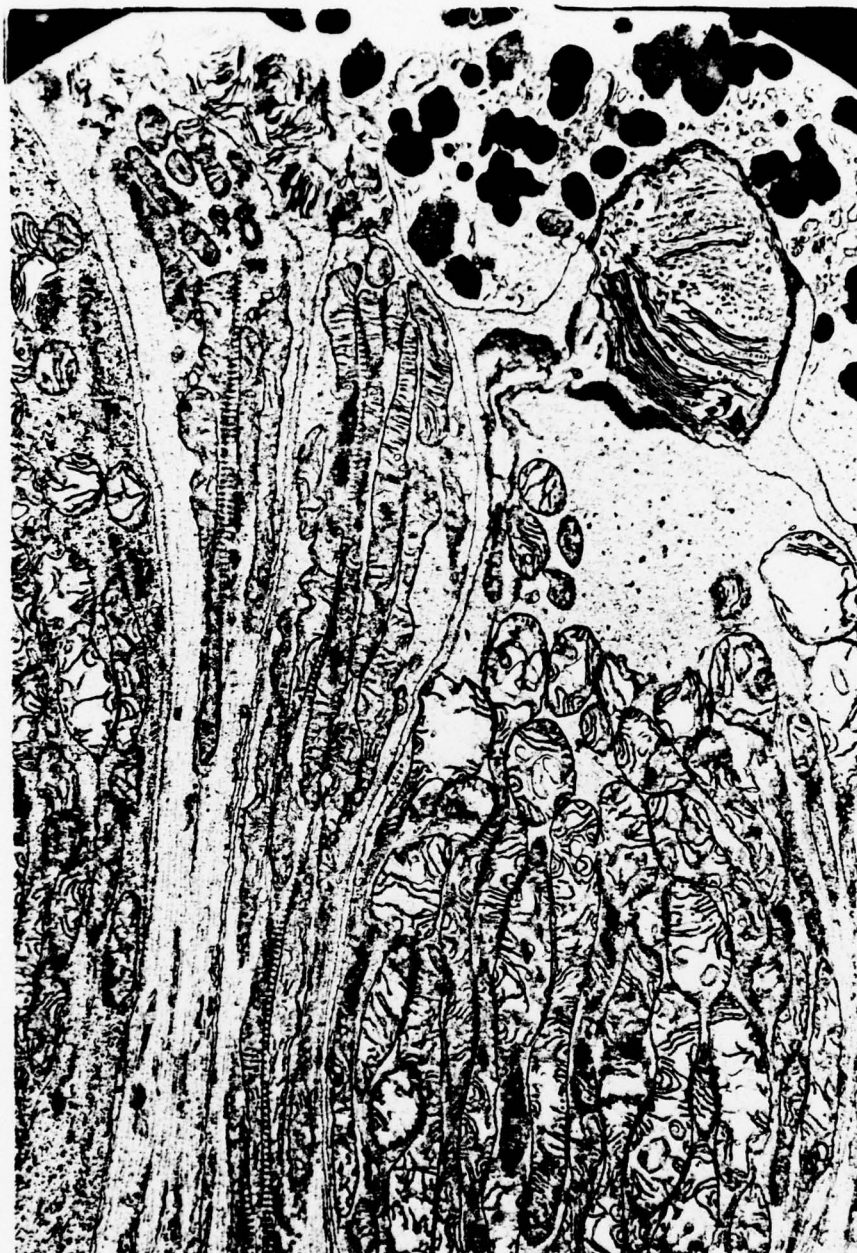

Figure 11

Electron micrograph (x10,500) showing a cone inner segment, distorted mitochondria, and distorted connection to its outer segment surrounded by more normal rod inner segments. This is graded a + change of the inner segments.

there is a necrotic segment present. Figure 13 (Plate II) shows 4+ changes with total necrosis of the inner segments.



Figure 14 (Plate II) shows 1+ changes in the outer nuclear layer. There is scattered pycnosis. Figure 15 (Plate

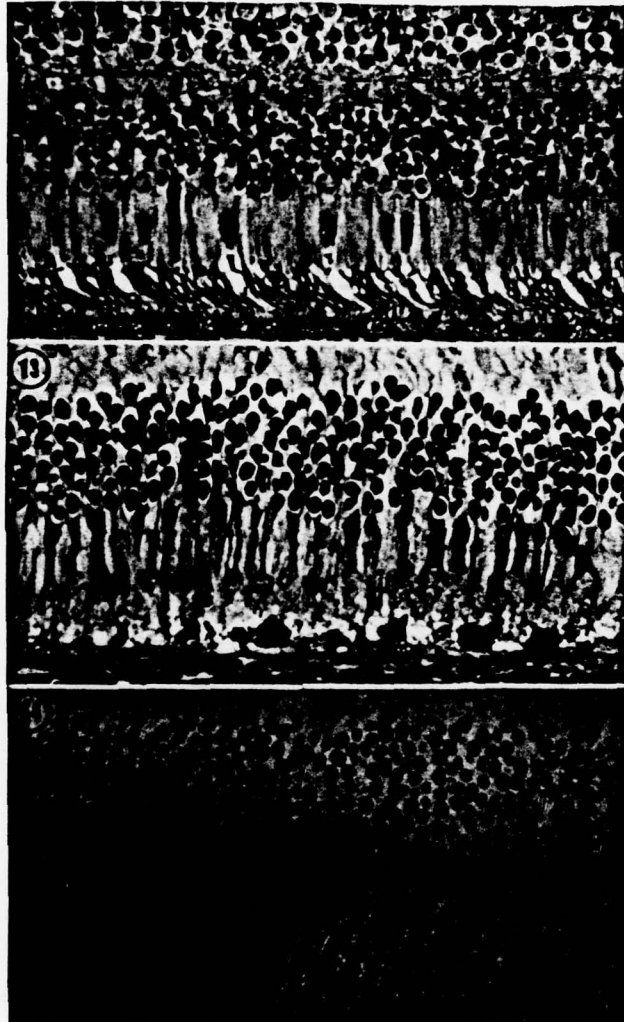

Figure 12

Light micrograph (x400) showing 1+ inner segment changes. Most segments are severely swollen and at least one is obviously necrotic.

Figure 13

Light micrograph (x400) showing total (4+) ne-

crosis of the inner segments. The outer segment and pigment epithelium are also destroyed.

Figure 14

Light micrograph (x400) showing 1+ changes in the outer nuclear layer where there is scattered pycnosis of nuclei.

(III) shows 4+ changes in the outer nuclear layer, but only + changes in the inner nuclear layer. There is extensive pycnosis in the outer nuclear layer while there is only

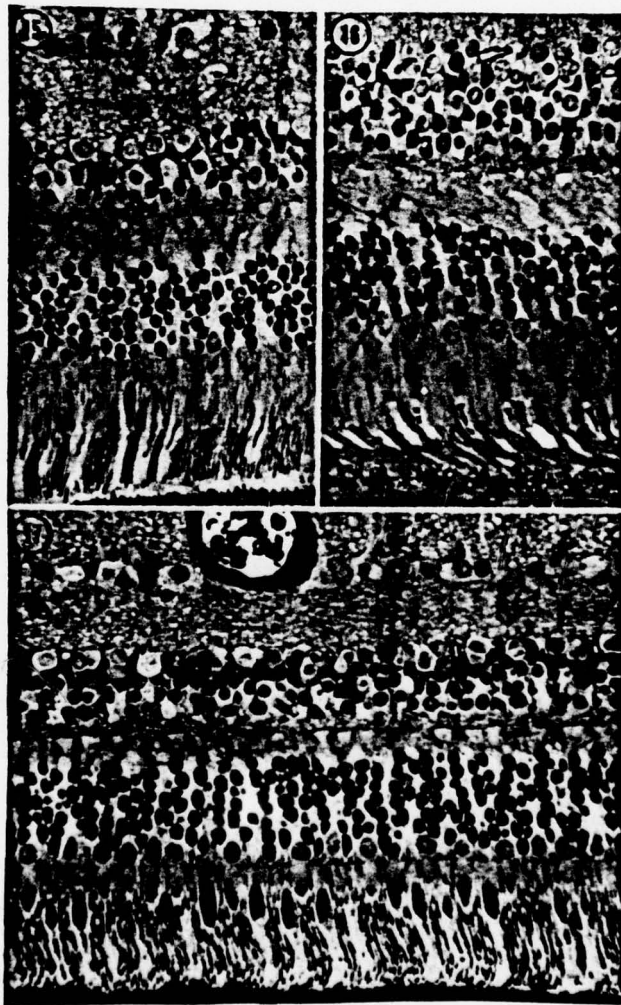

Figure 15

Light micrograph (x400) showing 4+ changes in the outer nuclear layer where there is extensive pycnosis of the nuclei. There is also swelling and some distortion of the cells of the inner nuclear layer.

Figure 16

Light micrograph (x400) showing 1+ changes of the outer nuclear layer with scattered pycnotic nuclei.

Figure 17

Light micrograph (x400) showing more extensive pycnosis of the inner nuclear layer, graded 2+.

swelling and occasional distortion of the nuclei in the inner nuclear layer. Figure 16 (Plate III) shows 1+ changes in the inner nuclear layer with more numerous pycnotic nuclei.

Figure 17 (Plate III) shows extensive pycnosis in the inner nuclear layer and is graded 2+ for this layer.

Figure 18 (Plate IV) shows 2+ changes in the ganglion cell layer. The cells are swollen and a few are necrotic. Figure 19 (Plate IV) shows 4+ changes in the ganglion cell layer as well as the outer nuclear layer with extensive changes and many pycnotic nuclei.

We have now exposed eighty-seven monkey eyes to six different wavelengths of light at retinal irradiances between five microwatts and 100 milliwatts per square centimeter of retina. Our evaluation has included over 3,000 ERG's and histologic sections of eighty-one eyes. Two hundred thirty-one plastic embedded blocks on twenty-six eyes have been evaluated and analyzed, so far. We have recorded damage grades on each block for six retinal layers, separately (pigment epithelium, outer segments, inner segments, outer nuclear layer, inner nuclear layer, and ganglion cell layer). These damage scores have been

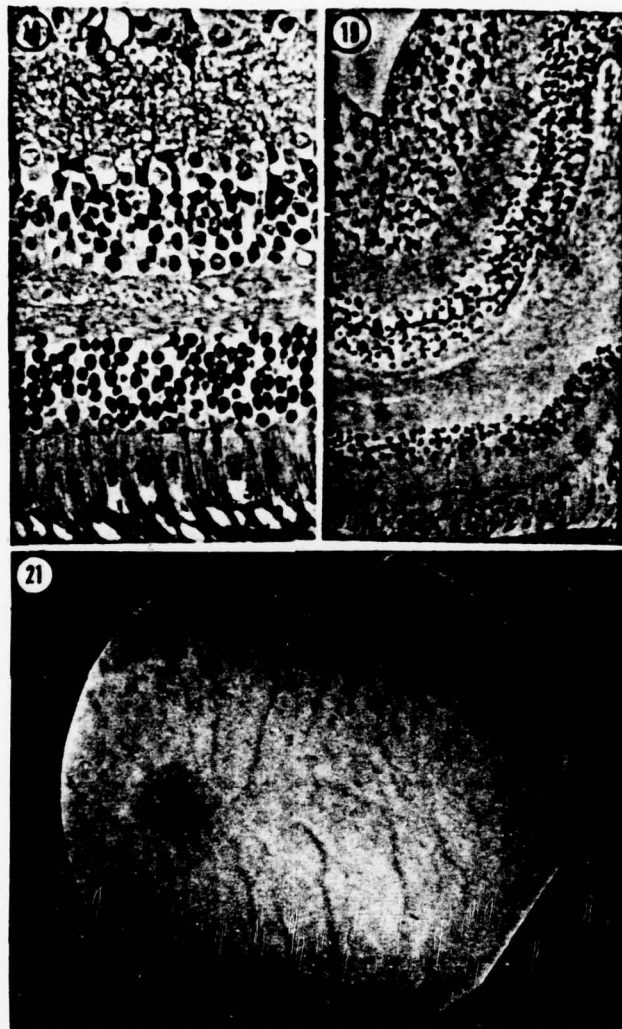

Figure 18

Light microscopy (x400) showing 2+ changes in the ganglion cell layer with swollen cells and a few necrotic cells.

Figure 19

Light micrograph (x180) showing extensive, 4+ changes in the ganglion cell layer as well as the outer nuclear layer. There are many pycnotic nuclei in each layer.



Figure 21

Fundus photograph of an eye with 4+ damage showing extensive loss of pigment epithelium. The central macula is better preserved. The demarcation line between severely damaged pigment epithelium and less damaged is very distinct. There was not a difference in light exposure level coincident with this demarcation line.

made into a histogram for each block, each representing an area of a fundus. Reproductions of these histograms have then been placed on drawings which depict the location in the fundus from which the blocks were taken. The resulting pattern of damage has been evaluated subjectively. In figure 20, block A1 includes the area around the disc and block A3 includes the central macula. The central macula is spared,

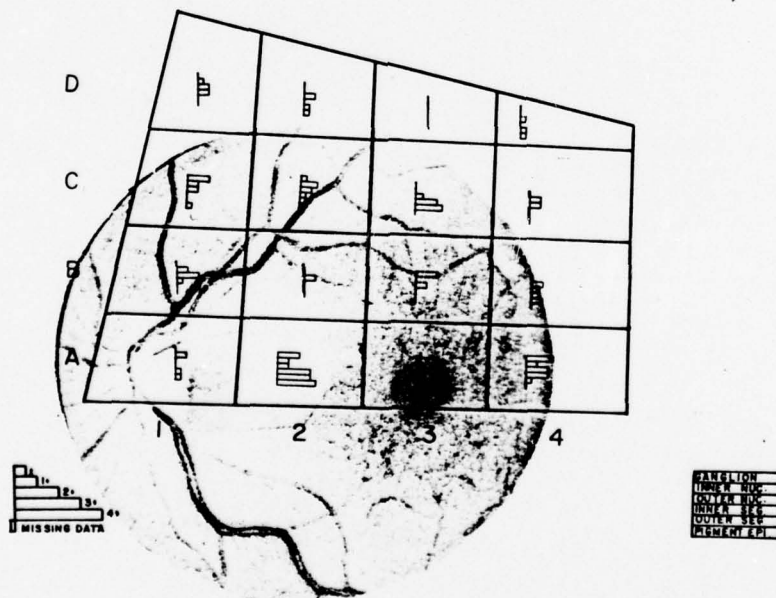

Figure 20

Diagram showing the areas of one eye from

which blocks were taken for histology. The histograms denote the grade of damage seen in that block for each of six retinal layers. The top of the histogram represents the inner layers while the bottom is the pigment epithelium. This is a sample of the procedure used in twenty-six eyes to describe the distribution of damage by areas and layers.

while the blocks on either side show more extensive changes. The area under the fiber layer next to the optic disc also shows less damage, as do the more peripheral areas.

The histological findings which we have described have not been found in unexposed normal eyes fixed by our methods. The degree and area of retina affected by these changes has paralleled the exposure level even though the exposure level was not known at the time the grading was performed. We, therefore, believe that these changes which we have described are a direct result of the exposure.

The findings of the histological evaluation of twenty-six eyes are that:

(1) The damage is very patchy and varies randomly as to the retinal layer and fundus area most affected, except for specific changes in and around the macular and the optic disc. (The central macular area consistently shows less damage than the area just surrounding the macula. The parafoveal and paramacular areas show the greatest amount of damage in all layers. The area underlying the thick nerve fiber layer adjacent to the disc is less affected.)

(2) As threshold is neared, the damage to the pigment epithelial and ganglion cell layers decreases most rapidly; and, at the lowest levels, the cone and the inner and outer segments are the only structures affected.

(3) In the macula, the thick internal layers may be severely damaged when the pigment epithelium and outer retinal layers show no changes.

The second area of interest is the relationship of functional change to histological change. As shown in figure 2, the flash ERG returns to near normal after two to four weeks in spite of widespread severe ophthalmoscopically and histologically observed damage. The ERG amplitudes continue to be depressed only in the most extensively damaged eyes.

Figure 21 (Plate IV) shows 4+ damage on a fundus photograph (see pages 19 and 20). There are widespread pigment epithelial defects present. Fluorescein angiography of the same fundus highlights the pigment epithelial defects in this severely damaged eye.

Histological sections are slightly more sensitive than the ERG in detecting damage, but in the case of blue light there is an extreme discrepancy. Figures 22, 23, 24, and 25 show the damage evaluation results for all four techniques for all eyes in each exposure group, plotted against exposure level. When a particular measure is repeated for different techniques in the same eye or in another eye exposed at the same level, each is plotted. Each dot on the graph represents a level of damage for one test occurring in one eye at that exposure level. In an attempt to detect the lowest level of damage, we have selected very sensitive grading criteria. This causes a higher proportion of false positive results. Therefore, we take 1+ to be the lowest level of definite light related damage. There are also a few 1+ scores which we suspect are artifactual, but

WHITE LIGHT

DAMAGE SCORE

mw/cm<sup>2</sup> (Retinal Surface)

Graph of damage scores for white light exposures plotted against retinal irradiance not corrected for ocular transmission. The threshold for minor damage is around  $10 \text{ mw/cm}^2$ .

-23-



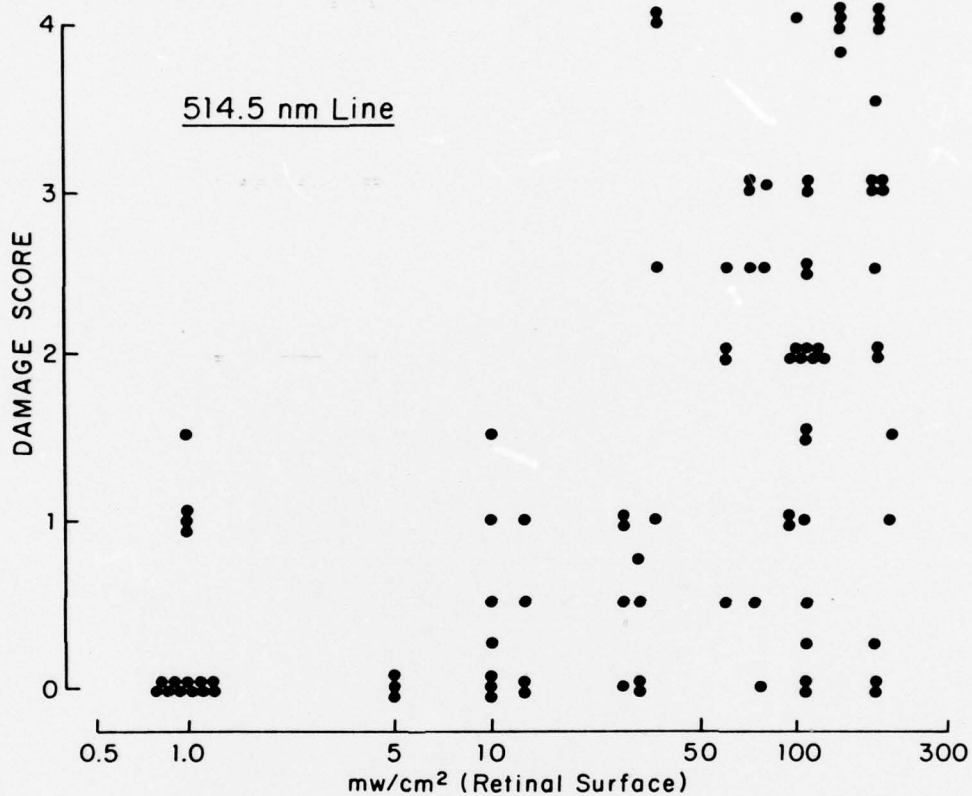

Figure 23

Graph of damage scores for 514.5 nm exposures plotted against retinal irradiance not corrected for ocular transmission. The threshold for damage is around 10 mw/cm<sup>2</sup>.

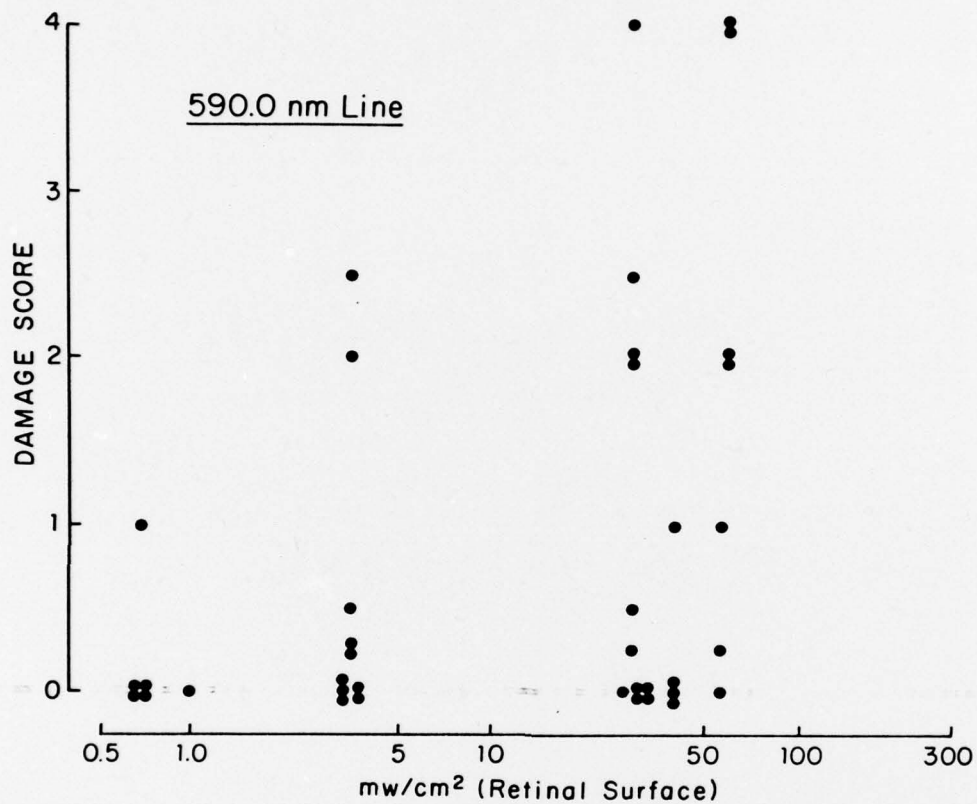

Figure 24

Graph of damage scores for 590 nm exposures plotted against retinal irradiance not corrected for ocular transmission. The threshold for damage appears to be around 10 mw/cm<sup>2</sup>.

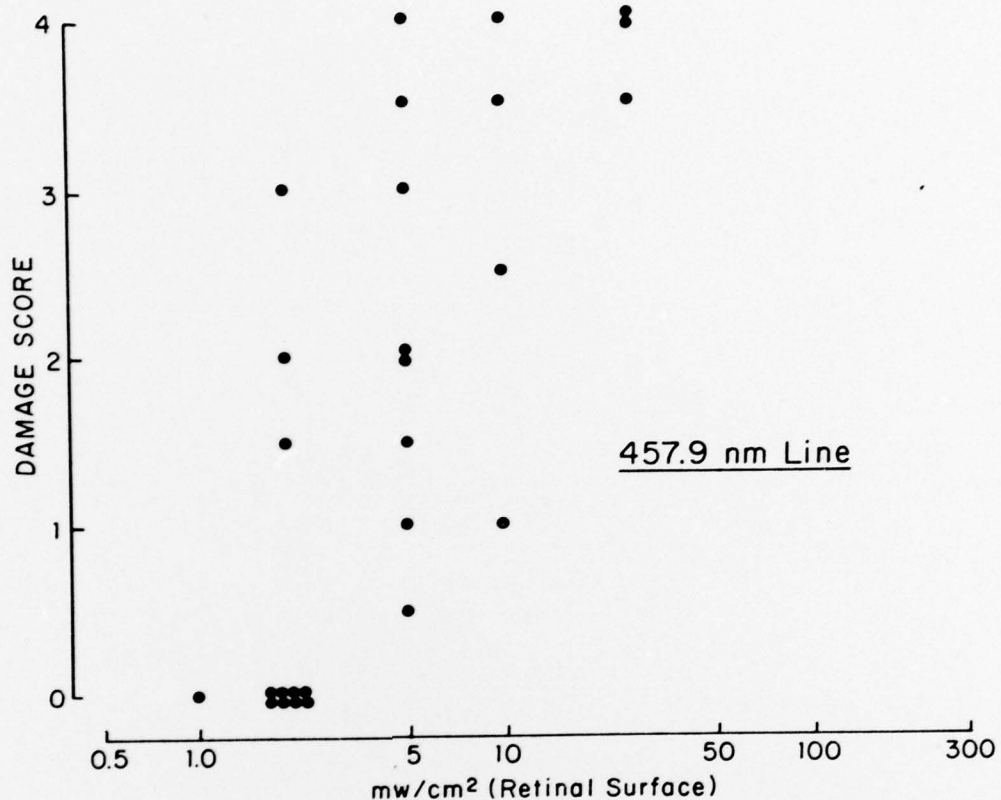

Figure 25

Graph of damage scores for 457.9 nm exposures plotted against retinal irradiance not corrected for ocular transmission. The threshold for damage is at least as low at 2 mw/cm<sup>2</sup> and may be slightly lower.

pathological comparisons in twenty-six eyes show little difference in damage between the several wavelengths as to which retinal layers sustain more damage. Figure 26 shows that the histological damage scores are the same or slightly lower than the ERG damage scores for the 514.5 nm line; but for the 457.9 nm line (figure 27), the histological damage is proportionately higher than the functional, ERG change.

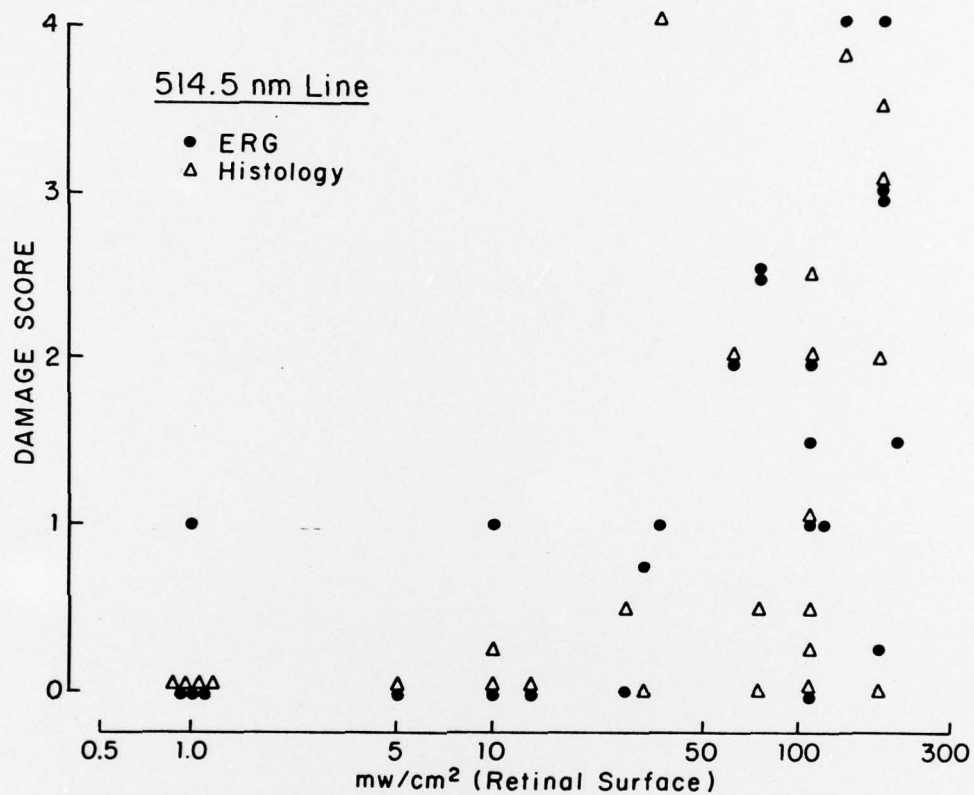

Figure 26

Graph of damage for 514.5 nm exposures measured by ERG scores (O) and by histology scores (Δ) plotted against retinal irradiance not corrected for ocular transmission. The ERG is of slightly less sensitivity in detecting damage.



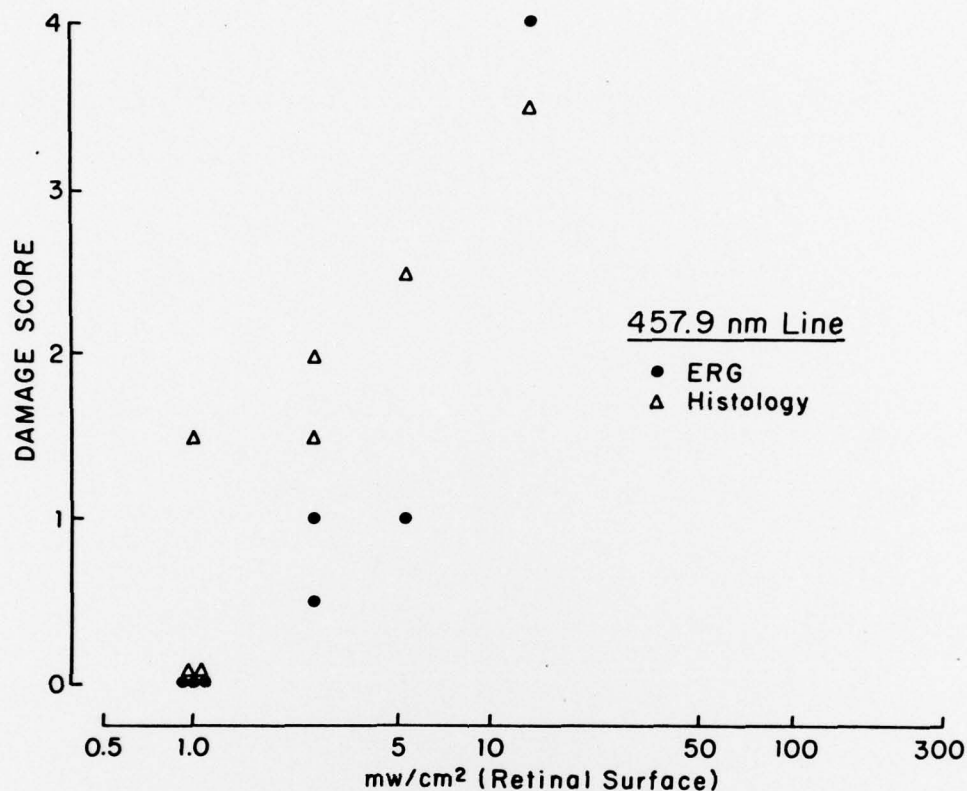

Figure 27

Graph of damage for 457.9 nm exposures by ERG scores (●) and histology scores (Δ) plotted against retinal irradiance not corrected for ocular transmission. The ERG is much less affected than the histology would suggest at this wavelength.

Figure 28 shows the damage threshold data for the 488 nm line plotted on the same axis with the ERG a-wave threshold for the same line. For this purpose, the ERG was produced with flashes from the exposure system with the monkey in the normal position for exposure. The monkey was dark adapted for twenty minutes. Neutral density filters were used to adjust the intensity of the beam, and a mechanical shutter was used to deliver 20 ms stimuli from the system. The ERG's were

recorded and measured by the same method as for exposures.

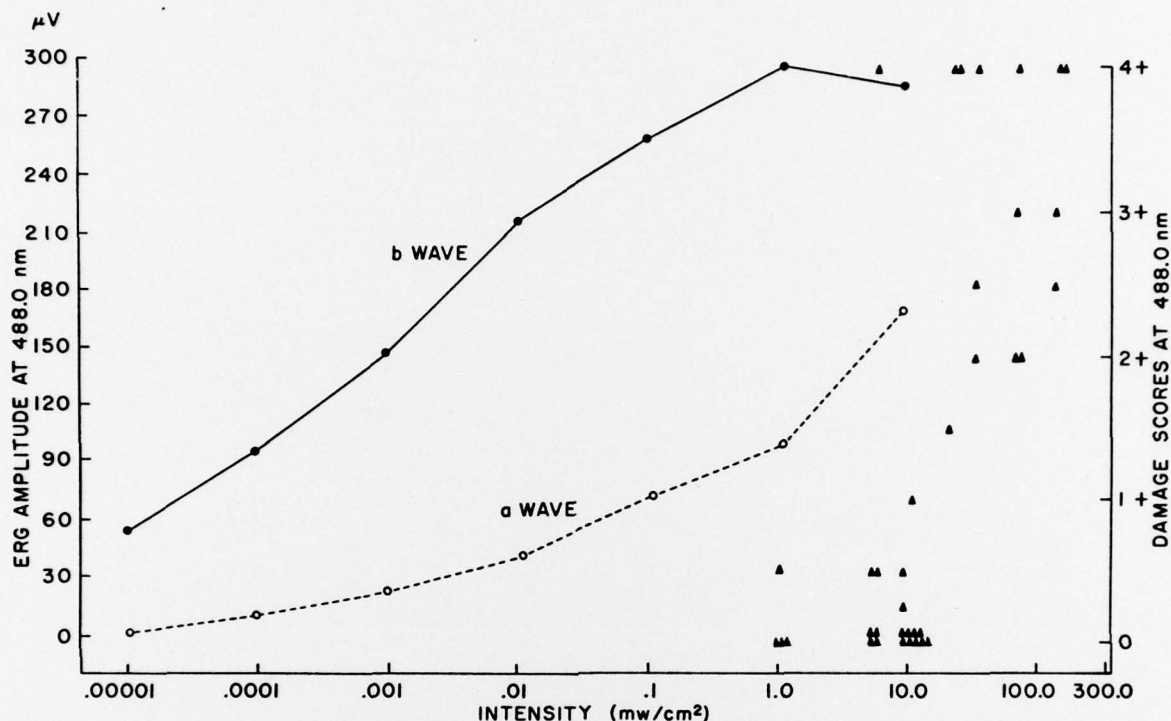

Figure 28

Graph of damage scores for 488.0 nm exposures plotted against retinal irradiance not corrected for ocular transmission. The a-wave response for a 20 ms exposure to the same measured light source is shown on the same irradiance scale. The 40  $\mu$ v a-wave threshold is about three log units less than the damage threshold.

Figure 29 gives relative luminances under several common conditions with four hour damage thresholds on the same scale. Human psychophysical matches were made between the exposing beam of the experimental apparatus in Maxwellian view and the diffuse reflection from a white card illuminated by a portion of the same beam. The photopic luminance of the card was measured directly with a photometer. The exposure beam

was measured, and the irradiance on the human retina was calculated. These ratios between retinal irradiance and photopic luminance were used to plot the damage thresholds on the common luminance scale.

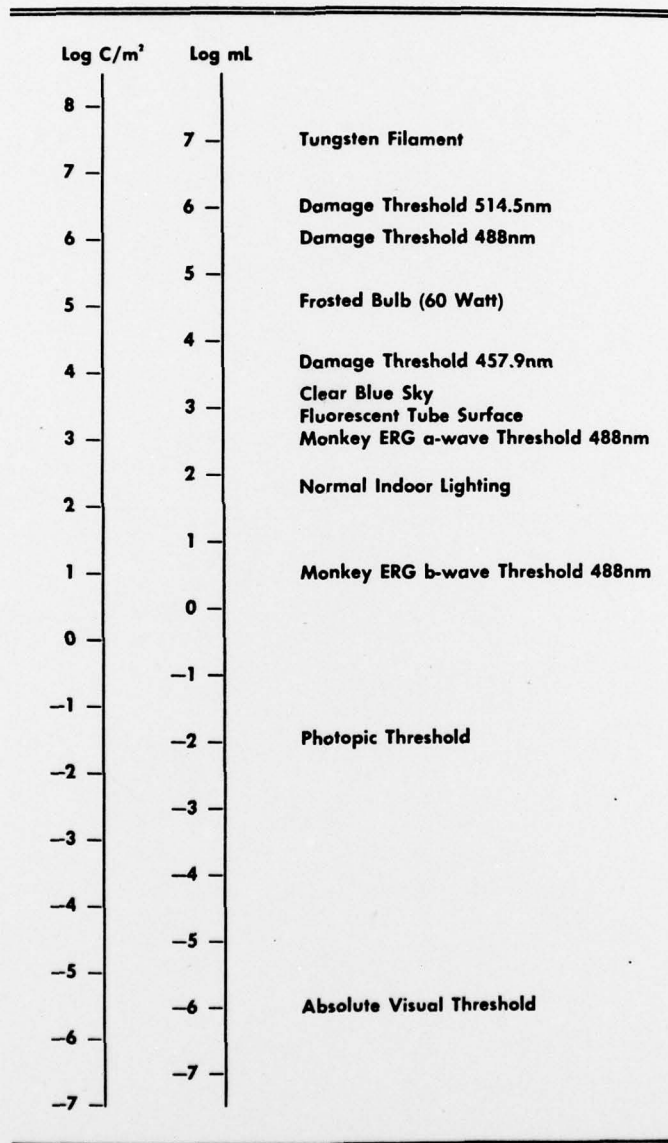

Figure 29

This figure shows the relative brightness of common objects compared with damage thresholds for three laser lines converted to luminances by human

psychophysical matching in the experimental apparatus. These matched ratios may differ from the calculated irradiance/luminance ratio by as much as 0.8 log unit.

#### DISCUSSION

The hypothesis that the receptors are primarily affected is not borne out by either the ERG or the histological data. The blue-light threshold is lower than the green-light threshold, and the receptors are not necessarily affected before the inner layers of the retina.

In the range within one log unit of threshold, all cellular elements of the retina are susceptible to direct light damage. Therefore, it appears unlikely that the visual pigment or the visual pigment cycle is uniquely related to the damage mechanism. Whatever the absorber is, it is more effective in the blue and is spread evenly throughout the retinal layers and throughout the fundus; except that the central macula appears protected while the peripheral macula, and just beyond, appears particularly susceptible. There is a discrepancy between the histologically observed damage and the functional damage shown by the ERG. This discrepancy is greater at shorter wavelengths. This might imply two mechanisms with different spectral sensitivities operating simultaneously--one effecting histologically observable damage and one producing more transient functional changes.

The distribution of damage within the fundus which we have found here is different from that which we described in rabbits (Lawwill, 1973). In rabbits the damage was concentrated along the visual streak where there is the highest concentration of



receptor cells. Since the damaged area was oblong in shape and any inhomogeneities of the round exposure field were concentric, the pattern was not an artifact of the exposure field. In the monkey the damage is slightly greater in an area seven to fifteen degrees from the fovea, but the difference is not as marked. This area in the monkey also contains the highest concentration of receptor cells, but no relationship between these factors is proved.

In the pigment epithelium, early damage is manifested by the disorientation of the pigment granules. They are no longer lined up parallel along the inner border of the pigment epithelial cells, but are distributed randomly in the inner two-thirds of the cell. This is associated with the configuration of the villae of the pigment epithelial cells, which appear shortened or absent. This change may reflect a retraction of the processes of the pigment epithelium in which some of the granules are located. Lipofuscin granules appear more numerous and the basal infolding is less prominent.

The threshold for measurable permanent retinal damage is surprisingly close to some everyday viewing conditions. The most intense conditions in everyday experience may be within one log unit of damaging levels of light, even though the retinal irradiance is reduced by a constricted pupil. As the light approaches the blue end of the spectrum, less brightness is required to cause damage because the damage threshold in irradiance is less and the same irradiance produces less brightness. It appears that there is a slight overlap between potential exposure and damage.

Sperling and Harwerth (1971) have found permanent psychophysical colored light threshold shifts in rhesus monkeys after exposures at even lower retinal irradiances. Marshall, Mellerio, and Palmer (1972) have seen specific cone outer segment changes in pigeons after twelve hour exposures at a retinal irradiance of about  $1 \text{ mw/cm}^2$  of white light. These findings are in reasonable agreement with our thresholds.

Though, it is likely that discomfort would preclude our enduring light levels which would be damaging, it is still possible that prolonged light exposure could potentiate aging of the retina in susceptible individuals. Further studies of additivity are necessary. We suspect additivity because one hour exposures on successive days at  $20 \text{ mw/cm}^2$  at 514.5 nm have produced the same damage expected for a single, four hour exposure. These initial findings must be substantiated by further investigation, but these results could suggest danger of retinal damage in humans under what are thought to be normal environmental conditions. If environmental conditions are so close to tolerance, it would not be unreasonable to postulate an increased aging effect on the retina by long term exposure to high level light. And, individual susceptibility would be expected to vary. One might ask if senile macular degeneration might be potentiated in susceptible individuals by a life time of high light levels.

#### SUMMARY

Threshold data for retina damage is reported for several lines of the argon and dye lasers for four hour exposures in

the rhesus monkey eye. The eye is found to be more sensitive to damage from the 457.9 nm line than from those of longer wavelengths. Histological evaluation of 231 areas in twenty-six eyes shows that there is no specific retinal layer more susceptible to light damage at any particular wavelength. Susceptibility varies throughout the retina, with higher thresholds in the center of the macula and around the optic disc. These findings suggest that visual pigment is not the sole mediator of retinal damage in chronic light exposure. The damage threshold for four hour exposures is three to four log units above the ERG a-wave threshold for 488 nm light, and within one log unit of the luminance provided by a bright snowy landscape. The damage threshold expressed in luminance for 457.9 nm light approaches the highest lighting conditions found in everyday life. Because of the differences between individuals, there may be people who will develop retinal damage at environmental levels of light. Some of the people who develop macular degeneration may be in this group.

## RECOMMENDATIONS

In light of the findings of this study, I would recommend continued investigation into the chronic effects of light on the retina - thresholds and mechanisms. The importance to the military is great because those levels of light which cause damage to the retina are close to everyday environmental levels, and in the military situation uncomfortably high levels might be endured to complete a mission which would not be endured in the normal civilian situation.

Two areas need further examination: (1) the increased sensitivity at the blue end of the visible spectrum and (2) the cumulative effect of repeated exposures.



# BIBLIOGRAPHY

- CLARKE, A.M., W.J. Geeraets and W.T. Ham, Jr. An equilibrium thermal model for retinal injury from optical sources. *Applied Optics* 8:1051-1054 (1969).
- GORDON, G.B., L.R. Miller and K.G. Bensch. Fixation of tissue culture cells for ultrastructural cytochemistry. *Experimental Cell Research* 31:440-443 (1963).
- HAM, W.T., Jr., H.A. Mueller and D.H. Sliney. Thermal vs. photochemical retinal radiation damage. *Nature* 260:153-155 (1976).
- LAWWILL, T., F. Sharp and N. Speed. Study of ocular effects of chronic exposure to laser radiation. Report #III, Army Contract DADA17-68-C-8105 (1973).
- LAWWILL, T. The ERG and its correlation with damage caused by chronic exposure to light. *Documenta Ophthalmologica Proceedings Series*, Vol. 2, Xth ISCERG Symposium, Los Angeles, August, 1972, pp. 65-76, (ed. Jerome T. Pearlman), W. Junk, The Hague (1974).
- LAWWILL, T., S. Crockett and G.J. Currier. Mechanisms of retinal damage from chronic laser radiation. Report #II, Army Contract DAMD17-74-C-4026 (1976).
- MARSHALL, J.A., J. Mellerio and D.A. Palmer. Damage to pigeon retina by moderate illumination. *Experimental Eye Research* 14:164-169 (1972).
- MILLONIG, G. Further observations on phosphate buffer for osmium solutions. *Fifth International Congress for Electron Microscopy*, p. 8 Academic Press:New York (1962).
- NOELL, W.K., V.S. Walker, B.S. Kang and S. Berman. Retinal damage by light in rats. *Invest. Ophthalmol.* 5:450-473 (1971).
- NOELL, W.K., M.C. Delmelle and R. Albrecht. Vitamin A deficiency effect on retina: dependence on light. *Science* 172:72-76 (1971).
- REYNOLDS, E.S. The use of lead citrate at high pH as electron-opaque stain in electron microscopy. *Journal of Cell Biology* 17:208-218 (1963).
- SABATINI, D.D., K. Bensch and R.J. Barnett. Cytochemistry and electron microscopy. The preservation of cellular ultrastructure and enzymatic activity by aldehyde fixation. *Journal of Biophys. Biochem. Cytology* 17:19-58 (1963).
- SPERLING, H.G. and R.S. Harwerth. Red-green cone interaction in increment threshold spectral sensitivity of primates. *Science* 172:180-184 (1971).

Security Classification

DOCUMENT CONTROL DATA - R & D

(Security classification of title, body of abstract and indexing annotation must be entered when the overall report is classified)

1. ORIGINATING ACTIVITY (Corporate author) Department of Ophthalmology University of Louisville School of Medicine		2a. REPORT SECURITY CLASSIFICATION	
		2b. GROUP	
3. REPORT TITLE Mechanisms of Retinal Damage from Chronic Laser Radiation, Thresholds and Mechanisms			
4. DESCRIPTIVE NOTES (Type of report and Inclusive dates) Annual Report (1 Nov 1976 - 31 Oct 1977)			
5. AUTHOR(S) (First name, middle initial, last name) Theodore Lawwill, M.D. Steve Crockett, Ph.D. Glenna Currier, B.S.			
6. REPORT DATE August 1977		7a. TOTAL NO. OF PAGES 41	7b. NO. OF FIGS 13
8a. CONTRACT OR GRANT NO. DAMD17-74-C-4026		9a. ORIGINATOR'S REPORT NUMBER(S) Four	
b. PROJECT NO.		9b. OTHER REPORT NO(S) (Any other numbers that may be assigned this report)	
c.			
d.			
10. DISTRIBUTION STATEMENT * This document has been approved for public release and sale; its distribution is unlimited.			
11. SUPPLEMENTARY NOTES		12. SPONSORING MILITARY ACTIVITY U.S. Army Medical Research and De- velopment Command, Washington, DC 20315	
13. ABSTRACT  This report concerns data produced on threshold exposures for chronic light damage to the retina in a rhesus monkey model. Thresholds for laser lines at 457.9, 488, 514.5 and 590 nm are repeated along with a description of the functional and anatomi- cal changes found.			



DISTRIBUTION LIST

4 copies

HQDA (SGRD-AJ)  
Fort Detrick  
Frederick, MD. 21701

12 copies

Defense Documentation Center (DDC)  
ATTN: DDC-TCA  
Cameron Station  
Alexandria, Virginia 22314

1 copy

Dean  
School of Medicine  
Uniformed Services University of the  
Health Sciences  
4301 Jones Bridge Road  
Bethesda, Maryland 20014

1 copy

Superintendent  
Academy of Health Sciences, US Army  
ATTN: AHS-COM  
Fort Sam Houston, Texas 78234